Applications of Sonography in Head and Neck Pathology (Medical Radiology)

From Springer
*ePub | *DOC | audiobook | ebooks | Download PDF*

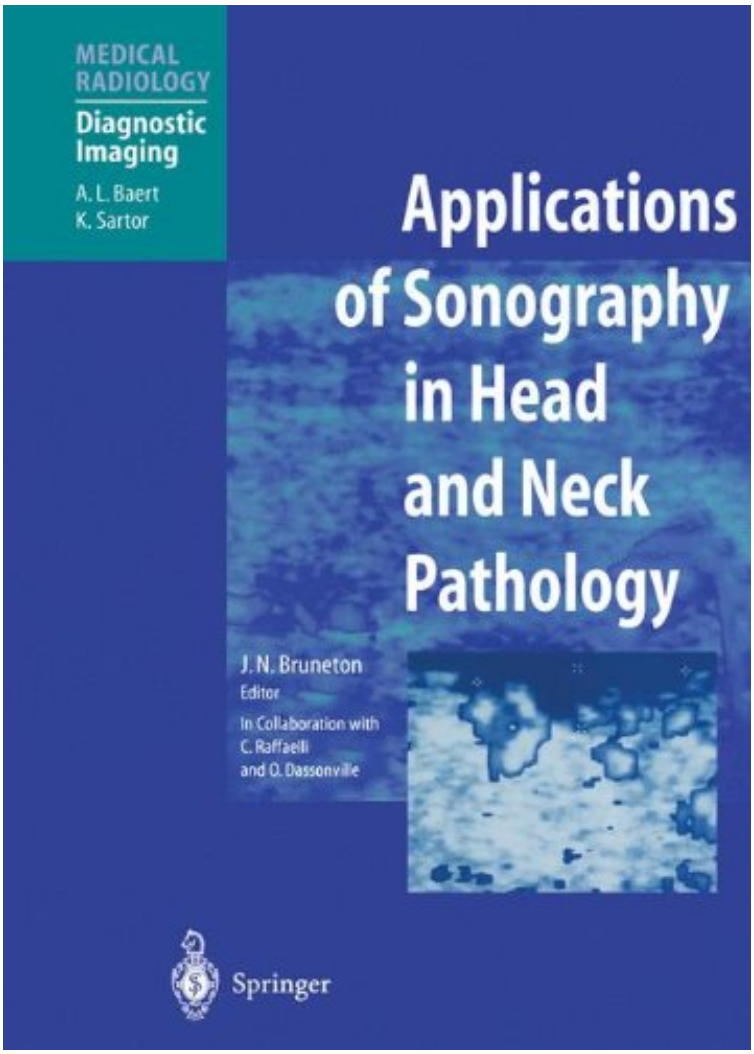

#9869005 in Books 2012-10-21 2014-09-12Original language:EnglishPDF # 1 10.63 x .82 x 7.60l, .0 #File Name: 3642629903334 pages | File size: 74.Mb

From Springer : Applications of Sonography in Head and Neck Pathology (Medical Radiology) before purchasing it in order to gage whether or not it would be worth my time, and all praised Applications of Sonography in Head and Neck Pathology (Medical Radiology):

Throughout the world, sonography is often the first and sometimes the only imaging modality to be used after clinical examination. This is particularly true for the cervical region. This book reviews the sonographic features of the

cervical structures, including the thyroid, parathyroids, salivary glands, lymph nodes, larynx and hypopharynx, and blood vessels. Detailed morphological descriptions of numerous pathological processes are provided, followed by thorough discussion of differential diagnostic problems. The role of all of the new technical modalities, including high-definition gray scale, enhanced color Doppler, and ultrasound contrast agents, is fully considered. The closing chapter is devoted to the use of cervical sonography in pediatrics.

From the Back CoverThroughout the world, sonography is often the first and sometimes the only imaging modality to be used after clinical examination. This is particularly true for the cervical region. This book reviews the sonographic features of the cervical structures, including the thyroid, parathyroids, salivary glands, lymph nodes, larynx and hypopharynx, and blood vessels. Detailed morphological descriptions of numerous pathological processes are provided, followed by thorough discussion of differential diagnostic problems. The role of all of the new technical modalities, including high-definition gray scale, enhanced color Doppler, and ultrasound contrast agents, is fully considered. The closing chapter is devoted to the use of cervical sonography in pediatrics.