(Free pdf) Atlas of CT Angiography: Normal and Pathologic Findings

## Atlas of CT Angiography: Normal and Pathologic Findings

Gratian Dragoslav Miclaus, Horia Ples  
audiobook / \*ebooks / Download PDF / ePub / DOC



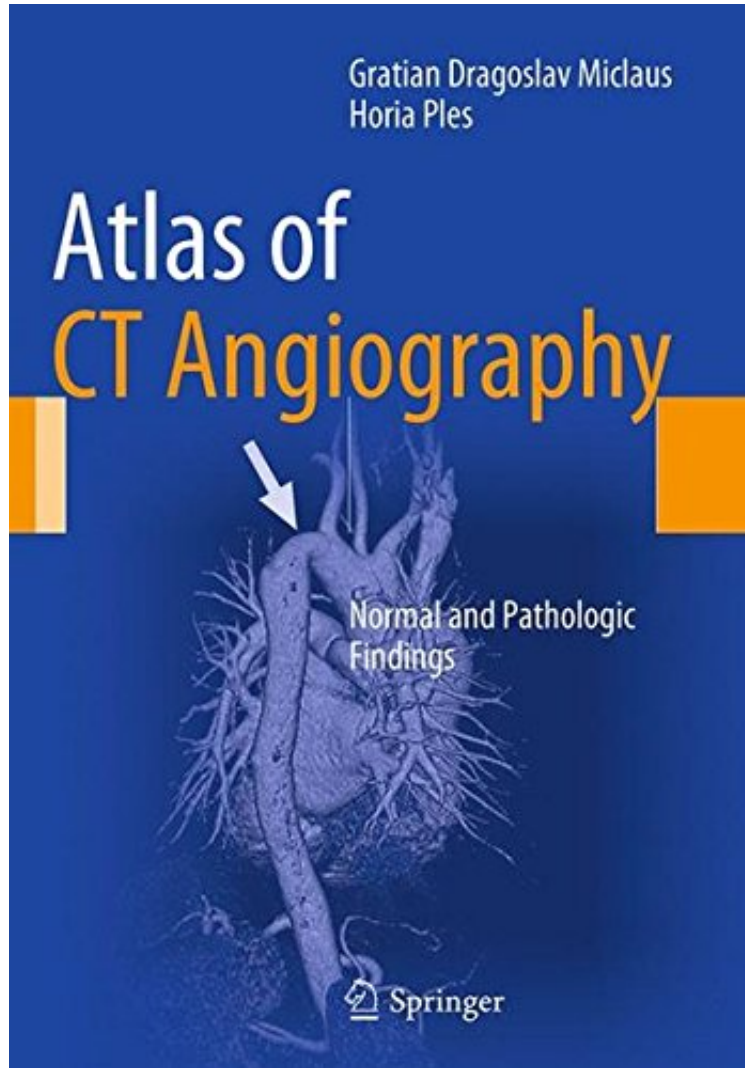

DOWNLOAD



+

READ ONLINE

#6338954 in Books 2016-08-23 2016-08-23Original language:EnglishPDF # 1 10.00 x .50 x 7.011, .0 #File Name: 3319356887198 pages | File size: 78.Mb

**Gratian Dragoslav Miclaus, Horia Ples : Atlas of CT Angiography: Normal and Pathologic Findings** before purchasing it in order to gage whether or not it would be worth my time, and all praised Atlas of CT Angiography: Normal and Pathologic Findings:

This atlas presents normal and pathologic findings observed on CT angiography with 3D reconstruction in a diverse range of clinical applications, including the imaging of cerebral, carotid, thoracic, coronary, abdominal and peripheral vessels. The superb illustrations display the excellent anatomic detail obtained with CT angiography and depict the

precise location of affected structures and lesion severity. Careful comparisons between normal imaging features and pathologic appearances will assist the reader in image interpretation and treatment planning and the described cases include some very rare pathologies. In addition, the technical principles of the modality are clearly explained and guidance provided on imaging protocols. This atlas will be of value both to those in training and to more experienced practitioners within not only radiology but also cardiovascular surgery, neurosurgery, cardiology and neurology.

From the Back Cover This atlas presents normal and pathologic findings observed on CT angiography with 3D reconstruction in a diverse range of clinical applications, including the imaging of cerebral, carotid, thoracic, coronary, abdominal, and peripheral vessels. The superb illustrations display the excellent anatomic detail obtained with CT angiography and depict the precise location of affected structures and lesion severity. Careful comparisons between normal imaging features and pathologic appearances will assist the reader in image interpretation and treatment planning, and the described cases include some very rare pathologies. In addition, the technical principles of the modality are clearly explained and guidance provided on imaging protocols. This atlas will be of value both to those in training and to more experienced practitioners within not only radiology but also cardiovascular surgery, neurosurgery, cardiology, and neurology.